Name: _____

Cross-Section of an Eye



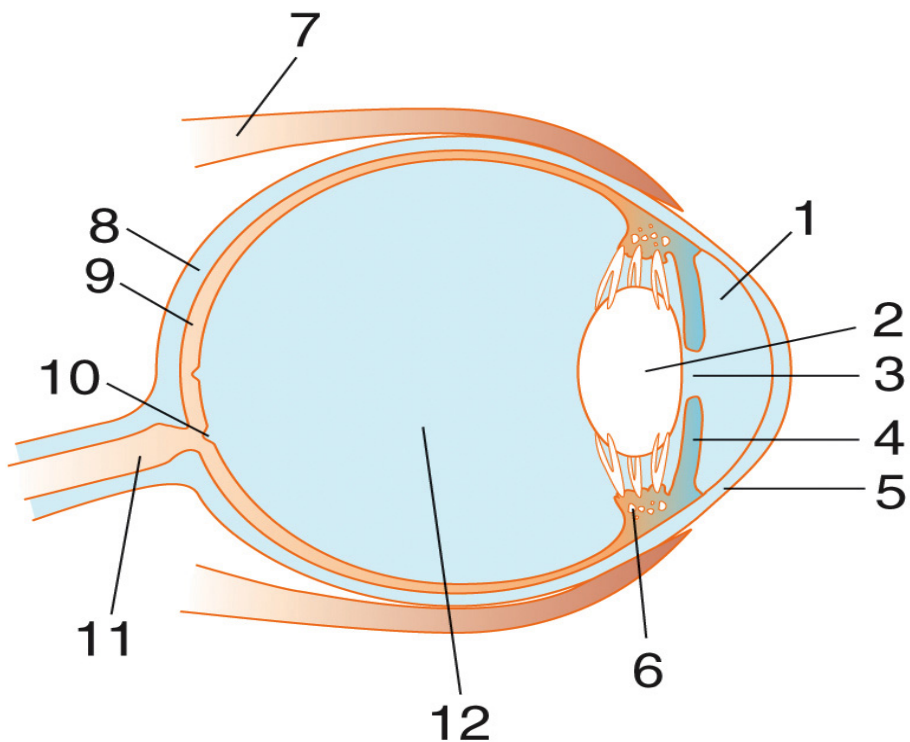

External structures

- ___ optic nerve
- ___ muscle
- ___ sclera
- ___ cornea
- ___ iris
- ___ pupil

Internal structures

- ___ aqueous humour
- ___ lens
- ___ ciliary body (or ciliary muscle)
- ___ vitreous humour
- ___ retina
- ___ blind spot